CrossMark

Citation: Park J, Kobayashi Y, Urayama KY, Yamaura H, Yatabe Y, Hida T (2016) Imaging Characteristics of Driver Mutations in *EGFR, KRAS*, and *ALK* among Treatment-Naïve Patients with Advanced Lung Adenocarcinoma. PLoS ONE 11(8): e0161081. doi:10.1371/journal.pone.0161081

Editor: Giancarlo Troncone, Universita degli Studi di Napoli Federico II, ITALY

Received: April 13, 2016

Accepted: July 31, 2016

Published: August 12, 2016

Copyright: © 2016 Park et al. This is an open access article distributed under the terms of the <u>Creative Commons Attribution License</u>, which permits unrestricted use, distribution, and reproduction in any medium, provided the original author and source are credited.

Data Availability Statement: All relevant data are within the paper and its Supporting Information files.

Funding: This study was supported by the National Cancer Center Research and Development Fund (23-A-18) and Health and Labour Sciences Research Grants for Clinical Research for Evidence-Based Medicine from the Ministry of Health, Labour, and Welfare of Japan.

Competing Interests: The authors have declared that no competing interests exist.

RESEARCH ARTICLE

Imaging Characteristics of Driver Mutations in *EGFR*, *KRAS*, and *ALK* among Treatment-Naïve Patients with Advanced Lung Adenocarcinoma

Jangchul Park^{1,2}*, Yoshihisa Kobayashi³, Kevin Y. Urayama⁴, Hidekazu Yamaura⁵, Yasushi Yatabe⁶, Toyoaki Hida¹

1 Department of Thoracic Oncology, Aichi Cancer Center Hospital, Nagoya, Japan, 2 Department of Respiratory Medicine, Nagoya East City Medical Center, Nagoya, Japan, 3 Department of Thoracic Surgery, Kinki University Faculty of Medicine, Osaka-Sayama, Japan, 4 Department of Human Genetics and Disease Diversity, Tokyo Medical and Dental University, Tokyo, Japan, 5 Department of Diagnostic and Interventional Radiology, Aichi Cancer Center Hospital, Nagoya, Japan, 6 Department of Pathology and Molecular Diagnostics, Aichi Cancer Center Hospital, Nagoya, Japan

* samasama75@gmail.com

Abstract

This study aimed to identify the computed tomography characteristics of treatment-naïve patients with lung adenocarcinoma and known driver mutations in EGFR, KRAS, or ALK. Patients with advanced lung adenocarcinoma (stage IIIB-IV) and known mutations in EGFR. KRAS, or ALK were assessed. The radiological findings for the main tumor and intra-thoracic status were retrospectively analyzed in each group, and the groups' characteristics were compared. We identified 265 treatment-naïve patients with non-small-cell carcinoma, who had EGFR mutations (n = 159), KRAS mutations (n = 55), or ALK rearrangements (n = 51). Among the three groups, we evaluated only patients with stage IIIB-IV lung adenocarcinoma who had EGFR mutations (n = 126), KRAS mutations (n = 35), or ALK rearrangements (n = 47). We found that ground-glass opacity at the main tumor was significantly more common among EGFR-positive patients, compared to ALK-positive patients (p = 0.009). Lymphadenopathy was significantly more common among ALK-positive patients, compared to EGFR-positive patients (p = 0.003). Extranodal invasion was significantly more common among ALK-positive patients, compared to EGFR-positive patients and KRAS-positive patients (p = 0.001 and p = 0.049, respectively). Lymphangitis was significantly more common among ALK-positive patients, compared to EGFR-positive patients (p = 0.049). Pleural effusion was significantly less common among KRAS-positive patients, compared to EGFRpositive patients and ALK-positive patients (p = 0.046 and p = 0.026, respectively). Lung metastases were significantly more common among EGFR-positive patients, compared to KRAS-positive patients and ALK-positive patients (p = 0.007 and p = 0.04, respectively). In conclusion, EGFR mutations were associated with ground-glass opacity, KRAS-positive tumors were generally solid and less likely to metastasize to the lung and pleura, and ALK-positive tumors tended to present with lymphadenopathy, extranodal invasion, and

lymphangitis. These mutation-specific imaging characteristics may be related to the biological differences between these cancers.

Introduction

The recent discovery of driver mutations, such as epidermal growth factor receptor (*EGFR*) mutations and anaplastic lymphoma kinase (*ALK*) rearrangements, has dramatically changed the treatment of lung cancer [1, 2]. For example, EGFR-tyrosine kinase inhibitors, such as gefitinib, erlotinib, or afatinib, have significant benefits in patients with *EGFR* mutations [3-7]. Furthermore, one trial of crizotinib reported a remarkable response rate and prolonged progression-free survival among patients with *ALK*-positive non-small cell lung cancer (NSCLC) [8-10]. Given these clinical findings, driver mutations have become increasingly important in the era of personalized therapies, as their identification can facilitate the selection of optimally targeted drugs that provide higher response rates and fewer toxicities than cytotoxic drugs [2, 11].

We have previously demonstrated that early-stage *ALK*-positive tumors exhibit a solid pattern without ground-grass opacity (GGO) [12]. Furthermore, we observed that advanced-stage *ALK*-positive tumors exhibit specific characteristics, such as a relatively small size, lymphadenopathy, and a solid growth pattern without GGO [13]. These findings led us to hypothesize that lung cancers might exhibit distinct imaging characteristics that are dependent on the cancer's molecular status. Therefore, we aimed to explore the potential imaging characteristics of the main tumor and intra-thoracic findings, as well as metastases and infiltration patterns, among patients with advanced-stage (stage IIIB–IV) lung adenocarcinoma and driver mutations in *EGFR*, *KRAS*, or *ALK*.

Materials and Methods

Cases

We retrospectively analyzed patients with treatment-naïve NSCLC who were evaluated at the Department of Thoracic Oncology of Aichi Cancer Center Hospital between July 2006 and March 2014. All patients' medical records were reviewed to extract data regarding their clinical characteristics. This study's design was obtained from the Ethics Committee of Aichi Cancer Center, and all patients provided written informed consent to undergo testing and treatment.

The cases were staged according to the seventh edition of The American Joint Committee on Cancer manual. Pathological specimens were obtained via transbronchial lung biopsy, endoscopic ultrasound-guided fine-needle biopsy, percutaneous core needle biopsy, or thoracentesis for pleural effusion. Each case was histologically analyzed using multiple slides from the corresponding tissue sections, which were classified according to World Health Organization's 2004 pathology criteria. This study was approved by the Ethics Committee of the Aichi Cancer Center Hospital (Nagoya, Japan).

Mutation analysis

Mutation analysis was performed to detect *EGFR* mutations, *KRAS* mutations, and *ALK* rearrangements. The mutation statuses of *EGFR*, *KRAS*, and *ALK* in fresh frozen tissue samples were analyzed via direct sequencing of reverse transcriptase polymerase chain reaction (RT-PCR) products. Paraffin-embedded tissues were evaluated using the Cycleave PCR technique for codons 719, 858, and 861 of *EGFR* and codon 12 of *KRAS*, and fragment analysis was

used for deletions in exon 19 and insertions in exon 20 of *EGFR* [14]. Immunohistochemistry or RT-PCR was used to screen for *ALK* gene rearrangements, according to previously reported procedures [13]. If positive results were obtained using either method, the *ALK* rearrangements were confirmed using fluorescent in-situ hybridization.

Computed tomography

Radiological findings from the initial diagnosis were retrospectively analyzed for each molecular subtype. Computed tomography (CT) was performed using 10-mm, 7-mm, 5-mm, or 2-mm of collimation, and all CT scans were reviewed to evaluate the main tumor's characteristics and intra-thoracic status. The main tumor was evaluated for the presence of a solid appearance (>50% solid components), partially solid appearance ($\leq 50\%$ solid components), consolidation, GGO, air bronchograms, and size (>3 cm or \leq 3 cm). Intra-thoracic findings were evaluated for the presence of adenopathy (defined as hilar, mediastinal, subclavicular, or axillary nodes with a short-axis dimension of ≥ 1 cm), extranodal invasion of the lymph nodes, lymphangitis, pleural effusion, pericardial effusion, and lung metastases. Consolidation on the CT image was defined as increased density of the lung parenchyma with obscuring of the pulmonary vessels, and GGO was defined as a hazy increase in attenuation that did not obscure the normal lung markings. Air bronchograms on the CT image were defined as air-filled bronchi that appeared as radiolucent branching bands within pulmonary densities. Extranodal invasion was defined as invasion of the adjacent tissue. All radiological terms were defined based on the Fleischner Society's glossary terms [15]. The largest diameter measurements in all cases were calculated manually using the picture archiving and communication system's electronic measurement tool. One radiologist (HY) and two chest physicians (JP and TH) reviewed the CT scans and reached their conclusions via consensus.

Statistical analysis

The characteristics of each molecular subtype were compared to the other subtypes (e.g., *EGFR*-positive patients were compared to *KRAS*-positive patients and *ALK*-positive patients). Furthermore, *EGFR*-positive patients were subdivided into three groups (exon 19 deletions, exon 21 L858R point mutations, and other mutations), and these groups were also compared. Patient characteristics were compared using the Wilcoxon/Kruskal–Wallis test or the χ^2 test, as appropriate. For the radiological analyses, we used Fisher's exact test or the χ^2 test, as appropriate. Differences with a *p*-value of <0.05 were considered statistically significant, and all analyses were performed using JMP software (version 10.0; SAS Institute Inc., Cary, NC, USA).

Results

Patients' characteristics

We identified 265 patients with driver mutations in *EGFR* (n = 159, 60%), *KRAS* (n = 55, 20.8%), and *ALK* (n = 51, 19.2%) (Table 1). However, one case with mutations in both *EGFR* and *KRAS* was excluded. The *ALK*-positive patients were generally diagnosed at a younger age (median age: 51 years), whereas patients with the other molecular subtypes were diagnosed at similar ages. Patients with *KRAS* mutations were significantly more likely to be male, compared to patients with *EGFR* mutations (p < 0.001) or *ALK* mutations (p < 0.001). There were also significant differences in the proportions of men and women in the subtype groups (p < 0.001). The majority of patients were diagnosed at stage IIIB–IV (stage I–IIIA vs. IIIB–IV p = 0.02). The distributions of mutations in *EGFR* were 73 (45.9%) exon 19 deletions, 64 (40.2%) exon 21 L858R point mutations, and 20 (13.9%) other mutations.

Table 1. Patients' characteristics.

Characteristics	Genetic alteration				<i>p</i> value			
	Total	EGFR+	KRAS+	ALK+	EGFR+ vs. KRAS+	EGFR+ vs. ALK+	KRAS+ vs. ALK+	
N	265	159 (60)	55 (20.8)	51 (19.2)				
Median age, years (range)	62.1 (29–89)	65 (30–89)	64 (36–84)	51 (29–80)	0.445	<0.001	<0.001	
Sex					<0.001	0.317	<0.001	
Male	143 (54)	55 (34.6)	45 (81.8)	22 (43.1)				
Female	122 (46)	104 (65.4)	10 (18.2)	29 (56.9)				
Histology					<0.001	0.734	0.041	
Adenocarcinoma	246 (92.8)	154 (96.9)	42 (76.3)	50 (98)				
Adenosquamous	1 (0.4)	0 (0)	1 (1.8)	0 (0)				
Squamous	7 (2.6)	2 (1.3)	5 (9.1)	0 (0)				
Large cell	4 (1.5)	1 (0.6)	3 (5.5)	0 (0)				
LCNEC	1 (0.4)	1 (0.6)	0 (0)	0 (0)				
NOS	5 (1.9)	1 (0.6)	3 (5.5)	1 (2)				
Sarcomatoid	1 (0.4)	0 (0)	1 (1.8)	0 (0)				
Stage								
I	8 (3)	7 (4.4)	1 (1.8)	0 (0)	0.831	0.027	0.054	
II	6 (2.3)	5 (3.1)	1 (1.8)	0 (0)				
IIIA	30 (11.3)	19 (12)	8 (14.6)	3 (5.9)				
IIIB	24 (9.1)	7 (4.4)	11 (20)	6 (11.7)				
IV	197 (74.3)	121 (76.1)	34 (61.8)	42 (82.4)				
EGFR mutation type								
19DEL		73 (45.9)	-	-				
L858R		64 (40.2)	-	-				
Other		22 (13.9)	-	-				

EGFR, epidermal growth factor receptor; KRAS, Kirsten rat sarcoma; ALK, anaplastic lymphoma kinase; LCNEC, large cell neuroendocrine carcinoma; NOS, not otherwise specified; Sarcomatoid, sarcomatoid carcinoma

doi:10.1371/journal.pone.0161081.t001

Main tumor findings

Among the three groups, we evaluated only patients with stage IIIB–IV lung adenocarcinoma who had *EGFR* mutations (n = 126), *KRAS* mutations (n = 35), or *ALK* rearrangements (n = 47) to avoid the influence of confounding factors such as tissue type and staging. The radiological findings regarding the main tumor are shown in <u>Table 2</u>. The majority of the patients exhibited solid tumors, rather than partially solid tumors. However, significant differences were observed in the distributions of having any GGO components (p = 0.014), and GGO components were significantly more common among *EGFR*-positive patients, compared to *ALK*-positive patients (p = 0.009). Air bronchograms were significantly more common among *EGFR*-positive patients, attractive patients (p = 0.04). *ALK*-positive patients were more likely to have a small tumor (≤ 3 cm), compared to *EGFR*-positive patients, although this difference was not statistically significant (p = 0.06). A representative example of the CT findings of GGO with solid components is shown in Fig 1A.

Intra-thoracic findings

Significant differences were observed between the three molecular subtypes in their distributions of lymphadenopathy, extranodal invasion, and lung metastases (p = 0.006, p = 0.002, and p = 0.008, respectively). The radiological characteristics of intra-thoracic findings are



Characteristics	Genetic alteration			<i>p</i> value			
	EGFR+	KRAS+	ALK+	EGFR+ vs. KRAS+	EGFR+ vs. ALK+	KRAS+ vs. ALK+	
N	126	35	47				
Solid	117 (92.9)	34 (97.1)	42 (89.4)	0.353	0.453	0.181	
Part solid	4 (3.2)	0 (0)	0 (0)	0.286	0.217	1	
Any GGO	21 (16.7)	2 (5.7)	1 (2.1)	0.101	0.009	0.392	
Consolidation	9 (7.1)	1 (2.9)	5 (10.6)	0.353	0.453	0.181	
Air bronchograms	31 (24.6)	3 (8.6)	7 (14.9)	0.04	0.17	0.387	
Size > 3cm	89 (70.6)	24 (68.6)	26 (55.3)	0.813	0.06	0.224	

Table 2. Imaging characteristics of the main tumor in stage IIIB-IV patients with lung adenocarcinoma.

EGFR, epidermal growth factor receptor; KRAS, Kirsten rat sarcoma; ALK, anaplastic lymphoma kinase; GGO, ground-grass opacity.

doi:10.1371/journal.pone.0161081.t002

shown in Table 3. *KRAS*-positive patients and *ALK*-positive were more likely to have lymphadenopathy, compared to *EGFR*-positive patients (p = 0.079 and p = 0.003, respectively). *ALK*-positive patients were significantly more likely to have extranodal invasion, compared to *EGFR*-positive patients or *KRAS*-positive patients (p = 0.001 and p = 0.049, respectively). Representative CT finding of extranodal invasion are shown in Fig 1B. *EGFR*-positive patients were significantly more likely to have lung metastases, compared to *KRAS*-positive patients or *ALK*-positive patients (p = 0.007 and p = 0.04, respectively). Pleural effusion was significantly less common among *KRAS*-positive patients, compared to *EGFR*-positive patients or *ALK*-positive patients (p = 0.046 and p = 0.026, respectively). *ALK*-positive patients were significantly more likely to have more lymphangitis, compared to *EGFR*-positive patients (p = 0.049). The relative distributions of the various characteristics among the different molecular subtypes are shown in Fig 2.

Radiological findings according to EGFR mutation subtype

We also analyzed the CT characteristics of the various *EGFR* mutation subtypes. However, there were no significant differences in the characteristics of the patients with exon 19 in-frame deletions, exon 21 L858R point mutations, and other mutations (<u>S1 Table</u>).

Discussion

In this study, we found that *EGFR* mutations were associated with GGO, *KRAS* mutations were associated with solid tumors that had low tendencies to metastasize to the lung and pleura, and *ALK* rearrangements were associated with lymph node involvement and lymphangitis. To the

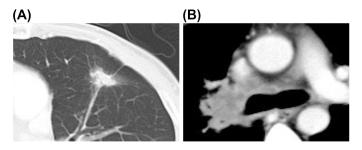

Fig 1. Computed tomography images of a lung adenocarcinoma showing ground-glass opacity with solid components. (A) Thoracic computed tomography reveals ground-glass opacity with solid components. (B) Thoracic computed tomography reveals extranodal invasion of the lymph nodes.

doi:10.1371/journal.pone.0161081.g001



Characteristics	Genetic alteration			p value			
	EGFR+	KRAS+	ALK+	EGFR+ vs. KRAS+	EGFR+ vs. ALK+	KRAS+ vs. ALK+	
N	126	35	47				
Lymphadenopathy	81 (64.3)	28 (80)	41 (87.2)	0.079	0.003	0.375	
Extranodal invasion	6 (4.8)	2 (5.7)	10 (21.3)	0.685	0.001	0.049	
Lung metastases	65 (51.6)	9 (25.7)	16 (34)	0.007	0.04	0.418	
Pleural effusion	52 (41.3)	8 (22.9)	22 (46.8)	0.046	0.513	0.026	
Pericardial effusion	4 (3.2)	2 (5.7)	3 (6.4)	0.483	0.341	0.9	
Lymphangitis	4 (3.2)	1 (2.9)	5 (10.6)	0.924	0.049	0.181	

Table 3. Imaging characteristics of the intra-thoracic findings in stage IIIB-IV patients with lung adenocarcinoma.

EGFR, epidermal growth factor receptor; KRAS, Kirsten rat sarcoma; ALK, anaplastic lymphoma kinase.

doi:10.1371/journal.pone.0161081.t003

best of our knowledge, this is the first study to evaluate the intra-thoracic radiological findings of advanced-stage lung adenocarcinoma with mutations in three common oncogenes: *EGFR*, *KRAS*, and *ALK*.

Our findings indicate that advanced ALK-positive lung adenocarcinoma was significantly associated with the presence of lymphadenopathy, lymph nodes with extranodal invasion, lymphangitis, and pleural effusion, and that these tumors were less likely to exhibit GGO components. We have also previously reported that the main tumor in early-stage ALK-positive lung adenocarcinoma is typically solid, with few GGO components and a low tumor disappearance rate [12]. Although we did not evaluate these specific characteristics in the present study, our results confirm that ALK-positive lung adenocarcinomas are typically solid, even at the advanced stage, which is likely due to their distinct pathological states [16, 17].

Our findings regarding the metastatic nature of *ALK* rearrangements are supported by those of other studies. For example, Choi et al. reported that *ALK*-positive lung cancers

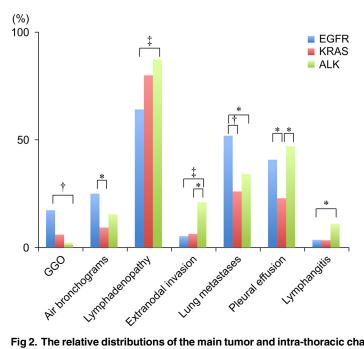

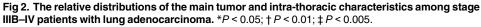

doi:10.1371/journal.pone.0161081.g002

exhibited a higher maximum standardized uptake value, and more common metastasis to lymph nodes and other organs, compared to *EGFR*-positive and wild-type lung cancers [18]. Furthermore, Halpenny et al. reported that ALK-positive lung adenocarcinomas are more likely to exhibit multifocal thoracic lymphadenopathy, compared to EGFR-positive lung adenocarcinomas, although they only included a relatively small number of ALK-positive patients (8 cases of stage IIIB and 18 cases of stage IV) [19]. Moreover, Doebele et al. reported that ALK-positive patients exhibited higher incidences of pericardial, pleural, and liver metastases [20]. Given that ALK-positive lung cancer involves the lymph nodes, there are several clinical treatment strategies (e.g., lymph node radiation after resection of the ALK-positive lung cancer). In addition, these characteristics of ALK-positive lung cancer could be useful in difficultto-diagnose cases (e.g., IHC-positive and FISH-negative or IHC-negative and FISH positive cases) [21, 22] However, these strategies are not supported by any reports or clinical trials, and to our best knowledge, little is known regarding the recurrence patterns for the various molecular subtypes. Therefore, future studies should examine the recurrence patterns for specific molecular subtypes, as this issue was outside the scope of the present study. Nevertheless, we confirmed that ALK-positive lung adenocarcinoma is typically solid, aggressive, and more likely to involve the local lymphatic system, compared to EGFR-positive lung cancer.

We also found that *ALK*-positive patients tended to have smaller tumors (\leq 3 cm) compared to those in *EGFR*-positive patients, suggesting that genomic state could influence the tumor size. Although this was not statistically significant (p = 0.06), this could be due to the low sample size. Further investigations of the relationship between genetic alterations and tumor sizes are warranted.

Our analyses also revealed that *EGFR* mutations were significantly associated with GGO components and air bronchograms. Other studies have reported that *EGFR* mutations were correlated with GGO components [23, 24, 25], although those studies typically examined early-stage cancers. Therefore, the clinical implication of GGO in advanced-stage lung cancer remains undetermined. However, Hsu et al. reported that advanced lung adenocarcinomas with wild-type *EGFR* were significantly associated with a larger tumor size and irregular shape, and that tumors with exon 19 deletions were associated with air bronchograms [26]. These findings are consistent with our results, although we did not observe any significant differences between the different *EGFR* mutation. Therefore, it may be related to the relatively small number of patients with each mutation. Therefore, it may be difficult to draw any definitive conclusions regarding the main tumor's mutation-specific characteristics in advanced-stage *EGFR*-positive lung cancer, although our findings indicate that *EGFR*-positive tumors exhibit unique characteristics, compared to the other molecular subtypes.

The present study also revealed that *EGFR* mutations in advanced lung carcinoma were more frequently associated with intra-thoracic metastases to the lung and pleura, and the absence of lymphadenopathy and extranodal invasion, compared to the *KRAS* and *ALK* mutations. Other studies have reported that distant metastases are observed in patients with *EGFR* mutations, which is consistent with this molecular subtype being associated with hematogenous metastasis [20, 27]. Furthermore, Shin et al. reported that *EGFR* mutations were associated with the presence and number of brain metastases among patients with pulmonary adenocarcinoma at the initial diagnosis [28]. In contrast, several studies have reported that *EGFR* mutations are associated with lower nodal stages [28, 29]. Therefore, our results suggests that *EGFR*-positive lung cancers exhibit more GGO components, less lymph node invasion, and a higher tendency to metastasize to other organs, compared to the *KRAS*- and *ALK*-positive subtypes.

Examining the correlations between specific imaging phenotypes and genomic findings is an emerging research topic. This field, which is called "radiogenomics," uses novel methods to examine the associations between radiological imaging phenotypes and gene expression patterns, and is anticipated to address the complex topics of cancer progression, metastasis, therapy resistance, and recurrence [30, 31]. Thus, imaging analyses are increasingly important for clinicians to implement personalized medicine that tailors the patient's treatment based on their molecular characteristics. The present study has several limitations. First, the retrospective single-center design is associated with various potential biases. Second, not all patient examinations were performed using the same protocol. Third, the slice thicknesses for the CT examinations might have influenced the radiological findings and our calculation of the main tumor's size. Fourth, we did not evaluate the molecular variants among *KRAS*-positive and *ALK*-positive patients, which might have provided more detailed information. Therefore, larger studies are needed to examine the precise natures and characteristics of these driver mutations. Fifth, we only evaluated advanced-stage lung cancers, not early-stage lung cancers. Sixth, although *ALK*-positive patients were more likely to have a small tumor compared to *EGFR*-positive patients, this may be because of indolent nature of *EGFR*-positive tumors.

Conclusions

Patients with *ALK*-positive lung adenocarcinoma tended to present with lymphadenopathy, extranodal invasion, and lymphangitis. In contrast, patients with *EGFR*-positive lung adenocarcinoma tended to present with GGO, and patients with *KRAS*-positive lung adenocarcinoma tended to present with a solid tumor that had limited tendency to metastasize to the lung and pleura. These findings indicate that lung cancers have distinct imaging characteristics that are determined by their specific molecular status. Therefore, this information may help clinicians define appropriate follow-up and treatment strategies for patients with NSCLC, based on their molecular status.

Supporting Information

S1 Table. Imaging characteristics according to *EGFR* mutation subtypes in stage IIIB–IV patients with lung adenocarcinoma. (DOCX)

Acknowledgments

All work in this study was performed at Aichi Cancer Center Hospital, Nagoya, Japan. No information that could identify the individual patients was included in this manuscript.

Author Contributions

Conceived and designed the experiments: JP TH.

Performed the experiments: JP TH YY HY.

Analyzed the data: JP YK TH KU.

Contributed reagents/materials/analysis tools: JP.

Wrote the paper: JP YK.

References

Paik PK, Johnson ML, D'Angelo SP, Sima CS, Ang D, Dogan S, et al. Driver mutations determine survival in smokers and never-smokers with stage IIIB/IV lung adenocarcinomas. Cancer 2012; 118: 5840–5847. doi: 10.1002/cncr.27637 PMID: 22605530

- Pao W, Girard N. New driver mutations in non-small-cell lung cancer. Lancet Oncol. 2011; 12: 175– 180. doi: <u>10.1016/S1470-2045(10)70087-5</u> PMID: <u>21277552</u>
- 3. Mitsudomi T, Kosaka T, Endoh H, Horio Y, Hida T, Mori S, et al. Mutations of the epidermal growth factor receptor gene predict prolonged survival after gefitinib treatment in patients with non-small-cell lung cancer with postoperative recurrence. J Clin Oncol. 2005; 23: 2513–2520. PMID: <u>15738541</u>
- Mok TS, Wu YL, Thongprasert S, Yang CH, Chu DT, Saijo N, et al. Gefitinib or carboplatin-paclitaxel in pulmonary adenocarcinoma. N Engl J Med. 2009; 361: 947–957. doi: <u>10.1056/NEJMoa0810699</u> PMID: <u>19692680</u>
- Maemondo M, Inoue A, Kobayashi K, Sugawara S, Oizumi S, Isobe H, et al. Gefitinib or chemotherapy for non-small-cell lung cancer with mutated EGFR. N Engl J Med. 2010; 362: 2380–2388. doi: <u>10.1056/</u> <u>NEJMoa0909530</u> PMID: <u>20573926</u>
- Zhou C, Wu YL, Chen G, Feng J, Liu XQ, Wang C, et al. Erlotinib versus chemotherapy as first-line treatment for patients with advanced EGFR mutation-positive non-small-cell lung cancer (OPTIMAL, CTONG-0802): a multicentre, open-label, randomised, phase 3 study. Lancet Oncol. 2011; 12: 735– 742. doi: 10.1016/S1470-2045(11)70184-X PMID: 21783417
- Yang JC, Wu YL, Schuler M, Sebastian M, Popat S, Yamamoto N, et al. Afatinib versus cisplatin-based chemotherapy for EGFR mutation-positive lung adenocarcinoma (LUX-Lung 3 and LUX-Lung 6): analysis of overall survival data from two randomised, phase 3 trials. Lancet Oncol. 2015; 16: 141–151. doi: 10.1016/S1470-2045(14)71173-8 PMID: 25589191
- Camidge DR, Bang YJ, Kwak EL, lafrate AJ, Varella-Garcia M, Fox SB, et al. Activity and safety of crizotinib in patients with ALK-positive non-small-cell lung cancer: updated results from a phase 1 study. Lancet Oncol. 2012; 13: 1011–1019. doi: <u>10.1016/S1470-2045(12)70344-3</u> PMID: 22954507
- Solomon BJ, Mok T, Kim DW, Wu YL, Nakagawa K, Mekhail T, et al. First-line crizotinib versus chemotherapy in ALK-positive lung cancer. N Engl J Med. 2014; 371: 2167–2177. doi: <u>10.1056/</u> NEJMoa1408440 PMID: 25470694
- Shaw AT, Kim DW, Nakagawa K, Seto T, Crino L, Ahn MJ, et al. Crizotinib versus chemotherapy in advanced ALK-positive lung cancer. N Engl J Med. 2013; 368: 2385–2394. doi: <u>10.1056/</u> NEJMoa1214886 PMID: 23724913
- 11. Mitsudomi T, Suda K, Yatabe Y. Surgery for NSCLC in the era of personalized medicine. Nat Rev Clin Oncol. 2013; 10: 235–244. doi: 10.1038/nrclinonc.2013.22 PMID: 23438759
- Fukui T, Yatabe Y, Kobayashi Y, Tomizawa K, Ito S, Hatooka S, et al. Clinicoradiologic characteristics of patients with lung adenocarcinoma harboring EML4-ALK fusion oncogene. Lung Cancer 2012; 77: 319–325. doi: 10.1016/j.lungcan.2012.03.013 PMID: 22483782
- Park J, Yamaura H, Yatabe Y, Hosoda W, Kondo C, Shimizu J, et al. Anaplastic lymphoma kinase gene rearrangements in patients with advanced-stage non-small-cell lung cancer: CT characteristics and response to chemotherapy. Cancer Med. 2014; 3: 118–123. doi: <u>10.1002/cam4.172</u> PMID: <u>24403104</u>
- Yatabe Y, Hida T, Horio Y, Kosaka T, Takahashi T, Mitsudomi T. A rapid, sensitive assay to detect EGFR mutation in small biopsy specimens from lung cancer. J Mol Diagn. 2006; 8: 335–341. PMID: 16825506
- Hansell DM, Bankier AA, MacMahon H, McLoud TC, Muller NL, Remy J. Fleischner Society: glossary of terms for thoracic imaging. Radiology 2008; 246: 697–722. doi: <u>10.1148/radiol.2462070712</u> PMID: <u>18195376</u>
- Shaw AT, Yeap BY, Mino-Kenudson M, Digumarthy SR, Costa DB, Heist RS, et al. Clinical features and outcome of patients with non-small-cell lung cancer who harbor EML4-ALK. J Clin Oncol. 2009; 27: 4247–4253. doi: <u>10.1200/JCO.2009.22.6993</u> PMID: <u>19667264</u>
- Rodig SJ, Mino-Kenudson M, Dacic S, Yeap BY, Shaw A, Barletta JA, et al. Unique clinicopathologic features characterize ALK-rearranged lung adenocarcinoma in the western population. Clin Cancer Res. 2009; 15: 5216–5223. doi: 10.1158/1078-0432.CCR-09-0802 PMID: 19671850
- Choi H, Paeng JC, Kim DW, Lee JK, Park CM, Kang KW, et al. Metabolic and metastatic characteristics of ALK-rearranged lung adenocarcinoma on FDG PET/CT. Lung Cancer 2013; 79: 242–247. doi: <u>10.</u> <u>1016/j.lungcan.2012.11.021</u> PMID: <u>23261227</u>
- Halpenny DF, Riely GJ, Hayes S, Yu H, Zheng J, Moskowitz CS, et al. Are there imaging characteristics associated with lung adenocarcinomas harboring ALK rearrangements? Lung Cancer 2014; 86: 190– 194. doi: <u>10.1016/j.lungcan.2014.09.007</u> PMID: <u>25312988</u>
- Doebele RC, Lu X, Sumey C, Maxson DA, Weickhardt AJ, Oton AB, et al. Oncogene status predicts patterns of metastatic spread in treatment-naive nonsmall cell lung cancer. Cancer 2012; 118: 4502– 4511. doi: <u>10.1002/cncr.27409</u> PMID: <u>22282022</u>

- Sun JM, Choi YL, Won JK, Hirsch FR, Ahn JS, Ahn MJ, et al. A dramatic response to crizotinib in a nonsmall-cell lung cancer patient with IHC-positive and FISH-negative ALK. J Thorac Oncol. 2012; 7: e36– 38. doi: 10.1097/JTO.0b013e318274694e PMID: 23154564
- Ren S, Hirsch FR, Varella-Garcia M, Aisner DL, Boyle T, Zhou C, et al. Atypical negative ALK breakapart FISH harboring a crizotinib-responsive ALK rearrangement in non-small-cell lung cancer. J Thorac Oncol. 2014; 9: e21–23. doi: 10.1097/JTO.00000000000013 PMID: 24518095
- Yano M, Sasaki H, Kobayashi Y, Yukiue H, Haneda H, Suzuki E, et al. Epidermal growth factor receptor gene mutation and computed tomographic findings in peripheral pulmonary adenocarcinoma. J Thorac Oncol. 2006; 1: 413–416. PMID: <u>17409892</u>
- Blons H, Cote JF, Le Corre D, Riquet M, Fabre-Guilevin E, Laurent-Puig P, et al. Epidermal growth factor receptor mutation in lung cancer are linked to bronchioloalveolar differentiation. Am J Surg Pathol. 2006; 30: 1309–1315. PMID: <u>17001163</u>
- Sabri A, Batool M, Xu Z, Bethune D, Abdolell M, Manos D, et al. Predicting EGFR mutation status in lung cancer: Proposal for a scoring model using imaging and demographic characteristics. Eur Radiol. 2016 Mar 30. In press.
- 26. Hsu JS, Huang MS, Chen CY, Liu GC, Liu TC, Chong IW, et al. Correlation between EGFR mutation status and computed tomography features in patients with advanced pulmonary adenocarcinoma. J Thorac Imaging 2014; 29: 357–363. doi: 10.1097/RTI.000000000000116 PMID: 25303964
- Laack E, Simon R, Regier M, Andritzky B, Tennstedt P, Habermann C, et al. Miliary never-smoking adenocarcinoma of the lung: strong association with epidermal growth factor receptor exon 19 deletion. J Thorac Oncol. 2011; 6: 199–202. doi: <u>10.1097/JTO.0b013e3181fb7cf1</u> PMID: <u>21178715</u>
- Shin DY, Na II, Kim CH, Park S, Baek H, Yang SH. EGFR mutation and brain metastasis in pulmonary adenocarcinomas. J Thorac Oncol. 2014; 9: 195–199. doi: <u>10.1097/JTO.00000000000000069</u> PMID: <u>24419416</u>
- Enomoto Y, Takada K, Hagiwara E, Kojima E. Distinct features of distant metastasis and lymph node stage in lung adenocarcinoma patients with epidermal growth factor receptor gene mutations. Respir Investig. 2013; 51: 153–157. doi: <u>10.1016/j.resinv.2013.02.004</u> PMID: <u>23978641</u>
- Colen R, Foster I, Gatenby R, Giger ME, Gillies R, Gutman D, et al. NCI workshop report: clinical and computational requirements for correlating imaging phenotypes with genomics signatures. Transl Oncol. 2014; 7: 556–569. doi: 10.1016/j.tranon.2014.07.007 PMID: 25389451
- Aerts HJ, Velazquez ER, Leijenaar RT, Parmar C, Grossmann P, Carvalho S, et al. Decoding tumour phenotype by noninvasive imaging using a quantitative radiomics approach. Nat Commun. 2014; 5: 4006. doi: <u>10.1038/ncomms5006</u> PMID: <u>24892406</u>