## Increased amyloid $\beta$ -peptide deposition in cerebral cortex as a consequence of apolipoprotein E genotype in late-onset Alzheimer disease

(phenotype/APOE4 gene)

D. E. SCHMECHEL<sup>\*†‡§</sup>, A. M. SAUNDERS<sup>\*‡</sup>, W. J. STRITTMATTER<sup>\*†‡</sup>, B. J. CRAIN<sup>†‡¶</sup>, C. M. HULETTE<sup>‡¶</sup>, S. H. JOO<sup>\*‡</sup>, M. A. PERICAK-VANCE<sup>\*‡</sup>, D. GOLDGABER<sup>||</sup>, AND A. D. ROSES<sup>\*†‡</sup>

Departments of \*Medicine (Neurology), <sup>†</sup>Neurobiology, and <sup>¶</sup>Pathology, and <sup>‡</sup>Joseph and Kathleen Bryan Alzheimer's Disease Research Center, Duke University Medical Center, Durham, NC 27710; <sup>§</sup>Durham Veteran's Administration Medical Center, Durham, NC 27705; and <sup>∥</sup>Department of Psychiatry, State University of New York at Stony Brook, Stony Brook, NY 11794

Communicated by Irving T. Diamond, June 17, 1993

ABSTRACT Amyloid  $\beta$ -peptide (A $\beta$ ) deposition in senile plaques and cerebral vessels is a neuropathological feature of Alzheimer disease (AD). We examined the possibility that commonly observed variability in A $\beta$  deposition in late-onset AD might be related to apolipoprotein E genotype (APOE gene; the two most common alleles are 3 and 4), since APOE4 is a susceptibility gene for late-onset AD and apolipoprotein E interacts strongly with A $\beta$  *in vitro*. In an autopsy series of brains of late-onset AD patients, we found a strong association of APOE4 allele with increased vascular and plaque A $\beta$  deposits. Late-onset AD patients with one or two APOE4 alleles have a distinct neuropathological phenotype compared with patients homozygous for APOE3.

Amyloid deposition in cerebral vessels and in senile plaques is one of the recognized neuropathological features of both early- and late-onset Alzheimer disease (AD) (1-3). A major component of these amyloid deposits is the  $\beta$ -peptide (A $\beta$ ) fragment of amyloid precursor protein (APP, protease nexin II, encoded on chromosome 21) (4–11). The role of A $\beta$  and APP in the pathogenesis of certain cases of early-onset AD is supported by the association of specific point mutations in APP with rare examples of autosomal dominant early-onset familial AD (12-16). In the much more common cases of late-onset AD, a direct role of  $A\beta$  and APP in the pathogenesis of AD is less likely. APP mutations have not been identified in sporadic and familial late-onset AD, and genetic linkage for late-onset AD has been excluded on chromosome 21 (17, 18). In addition, the degree of amyloid deposition in late-onset AD, particularly for cerebral vessels, can vary widely from case to case (18-22).

We have recently provided evidence that apolipoprotein E (apoE) allele  $\varepsilon 4$  (APOE4 gene; located on chromosome 19) is a susceptibility gene or risk factor in both sporadic and familial late-onset AD (23-25) and is inherited as an autosomal codominant trait. The possible involvement of apoE in late-onset AD is based on several findings in addition to the reported increase of APOE4 gene frequency (23, 24). apoE appears to play an important role in nerve cell injury and regeneration (26). The role of apoE isoforms in neuronal injury may involve not just facilitation of cholesterol transport but also interactions that result in targeting or sequestering of proteins (27). Furthermore, apoE is found in close association with amyloid deposits in vessels and plaques in AD as well as in other amyloidoses such as Creutzfeldt-Jakob disease and kuru (23, 28, 29). A specific role for apoE in AD-related pathology is suggested by the high-avidity

binding of apoE isoforms in vivo with  $A\beta$  and the significantly different binding characteristics of the apoE4 isoform with  $A\beta$  compared with the apoE3 isoform (30, 31).

To test whether APOE genotype might be associated with a distinctive neuropathological phenotype, we examined the extent of amyloid deposition in autopsy-confirmed cases of sporadic late-onset AD in patients with defined APOE genotype, using routine neuropathological reports and examination of Congo red- and immunostained slides. We found that patients with sporadic late-onset AD who have one or two copies of APOE4 have a distinctive neuropathological phenotype of greatly increased vascular and plaque amyloid deposits compared with patients homozygous for APOE3.

## **MATERIALS AND METHODS**

**Case Selection and** APOE Genotyping. Frozen and formalinfixed material from 143 patients with autopsy-confirmed cases of late-onset AD without affected family members and without other neurological disease in the period 1985–1992 was obtained through the Kathleen Bryan Brain Bank at Duke University. All cases satisfied National Institutes of Health and Consortium to Establish a Registry for Alzheimer's Disease criteria (1, 2). APOE genotyping for each patient was carried out as previously described, using amplification by polymerase chain reaction (24, 32, 33).

Neuropathological Analysis. Information on age at death, apparent duration of illness, gender, brain weight, mention of amyloid deposits in cerebral vessels (Congo red stain), and description of number of neuritic plaques (69 cases) and neurofibrillary tangles (95 cases) from modified King's silverstained sections (34) were taken from the original neuropathological reports. Each count represented a single microscopic field felt to be the most affected area in that tissue section; a  $10 \times$  objective was used for plaques (field of 2.92 mm<sup>2</sup>) and a  $20 \times$  objective for tangles (field of 0.72 mm<sup>2</sup>). Counts were truncated at 100 per field.

Analysis of Congo Red-Stained Material for Vascular Amyloid. A subset of 53 patients was chosen by selecting in chronological order those cases for which Congo red-stained slides had previously been prepared. Forty of the 53 autopsy reports specifically mentioned vascular amyloid and formed one set of blinded observations completed before genotyping. Mention of vascular amyloid was graded as follows: no evident amyloid deposits, grade 0; trace amyloid deposits including one positive vessel, grade 1; and readily identifiable vascular amyloid, grade 2. In addition, a single Congo red-stained slide of frontal cortex and of hippocampus from each of the 53 patients was examined double-blind for extent

The publication costs of this article were defrayed in part by page charge payment. This article must therefore be hereby marked "*advertisement*" in accordance with 18 U.S.C. §1734 solely to indicate this fact.

Abbreviations: AD, Alzheimer disease;  $A\beta$ , amyloid  $\beta$ -peptide; APP, amyloid precursor protein.

of vascular amyloid by three observers (D.E.S., C.M.H., and B.J.C.), using the above grading system (average inter-rater agreement of 85%).

Immunocytochemical Methods. Six APOE4/4 patients, eight APOE3/3 patients, and five APOE3/4 patients were randomly selected without knowledge of neuropathological report. Paraffin sections (6-8  $\mu$ m thick) of hippocampal region and frontal lobe were treated to remove paraffin, treated with 90% (wt/wt) formic acid for 3 min, and washed, and then  $A\beta$  was localized by immunoreactions using either monoclonal antibody 4D12/2/6 to A $\beta$  fragment 8-17 [courtesy of George Glenner and David Alsop (4, 5)] or 10D5 to  $A\beta$ -(1–28) [courtesy of Athena Neuroscience (San Francisco)] (6)]. Both antibodies provided excellent localization of plaque and vascular amyloid (4-6). Sections from different patients were allowed to react in parallel with identical antibody dilution and enzymatic detection steps, using the ABC method (Vectorstain, Burlingame, CA). Controls allowed to react in parallel were unstained (for example, see figure 4A of ref. 23). Semiadjacent sections (untreated with formic acid) were used to demonstrate neuritic plaques with monoclonal antibody SMI-34 to 164-kDa-neurofilament protein (Sternberger-Meyer, Jarrettsville, MD). The apoE immunoreactivity was localized by using a polyclonal antibody to human apoE which recognizes apoE2, apoE3, and apoE4 isoforms on Western blots (courtesy of Joel Morrisett, Baylor College of Medicine).

Analysis of Immunocytochemical Material. Using a  $16 \times$  contrast interference objective, we selected three fields in regions of maximal plaque density for each section and drew plaque outlines on a divided grid covering 0.25 mm<sup>2</sup> by using a camera lucida. Percentage of area occupied by A $\beta$  deposits

was estimated by percentage of grid boxes containing any portion of an immunoreactive plaque or vessel. All drawing and rating was done blinded to patient and genotype (interrater reliability was 85%). Representative fields were photographed with a Zeiss photomicroscope.

Statistical Analysis. Data were entered in a Statgraphics package and multiple analysis of variance was used to describe the relationships between variables. No significant differences existed between the set of 143 cases or the various subsets for age at death, duration of illness, or gender ratio.

## RESULTS

Increased  $A\beta$  Deposits in Cerebral Cortex of Sporadic AD Patients Homozygous for APOE4. Immunocytochemistry for  $A\beta$  in brains of patients with sporadic late-onset AD demonstrated striking differences between immunostained sections of cerebral cortex from APOE3/3 and APOE4/4 patients (Fig. 1 A and B). Sections from APOE3/3 patients usually show little to no vascular staining and faintly immunoreactive plaques (Fig. 1A), while sections from APOE4/4 patients are commonly darkly stained with abundant immunoreactive vessels on the cerebral surface and strongly immunoreactive plaques and vessels in the parenchyma (Fig. 1B). Sections from APOE4/4 brains can often be differentiated from sections from APOE3/3 brains without a microscope.

apoE immunoreactivity was observed in cerebral vessels, neurons, glial cells, senile plaques, and neurofibrillary tangles as described in previous reports (22, 23, 28, 29). Like  $A\beta$ immunoreactivity, apoE immunoreactivity is enhanced after formic acid treatment (31). There was no major difference in the localization or intensity of apoE immunoreactivity in

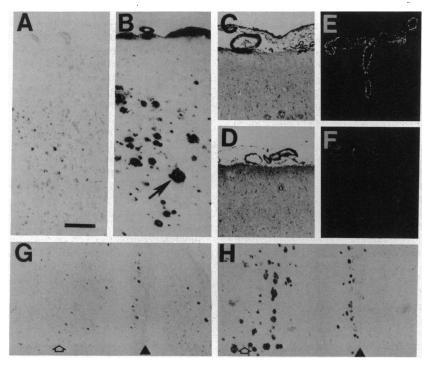

FIG. 1.  $A\beta$  and apoE immunolocalization in formic acid-treated paraffin sections of middle frontal gyrus (A, B, C, D) and hippocampus (G, H) of two patients with sporadic late-onset AD. Increased numbers of intensely  $A\beta$ -immunoreactive vessels and plaques are found in frontal cortex of the APOE4/4 patient (B) compared with the APOE3/3 patient (A). In hippocampus of the same patients, subiculum (open arrows) and molecular layer of dentate gyrus (arrowheads) also display more  $A\beta$ -immunoreactive plaques in the APOE4/4 patient (H) compared with the APOE3/3 patient (G). Cerebral vessels on the cortical surface and within the cortical plate (arrow, B) are strongly  $A\beta$  immunoreactive in the APOE4/4 patient; the subpial region or layer I of cerebral cortex displays ribbonlike diffuse  $A\beta$  immunoreactivity. Congo red-stained sections from the above pair of patients show the same differences in vascular amyloid deposition. Viewed under polarized light, cerebral vessels from the APOE3/3 patient (F). Despite the marked difference in  $A\beta$  immunoreactivity, the intensity of apoE immunoreactivity is similar in the two patients (non-formic-acid-treated sections of middle frontal gyrus: C, APOE4/4 patient; D, APOE3/3 patient). In particular, cerebral vessels are apoE immunoreactive in both genotypes. (All slides were photographed at ×68; bar in A indicates 200  $\mu$ m.)

APOE3/3 cases compared with APOE4/4, including immunoreactive cerebral vessels observed in both genotypes (Fig. 1 C and D).

Retrospective Analysis of Vascular Amyloid in Autopsy Reports. In 40 available autopsy reports, retrospective grading revealed a significant dose-related increase of vascular amyloid with number of APOE4 alleles (P < 0.00001). Typically, no vascular amyloid was mentioned for most APOE3/3 cases, trace vascular amyloid was recorded for APOE3/4 cases, and large amounts were observed in most APOE4/4 cases (Table 1).

**Prospective Blinded Analysis of Vascular Amyloid in Congo** Red-Stained Material. We also examined prospectively Congo red-stained sections of hippocampus and frontal cortex from 53 patients and confirmed a highly significant association (P < 0.00001) between the extent of Congo red-positive amyloid angiopathy and dose of APOE4 allele (Table 1). The typical difference in Congo red staining is illustrated in Fig. 1 E and F. Such amyloidotic vessels were not necessarily present throughout a given cortical region in APOE4 homozygotes, but often they predominated in the depths of sulci such as the hippocampal fissure.

Immunochemical Detection of Vascular Amyloid. A $\beta$ immunoreacted sections from a subset of 19 of the 53 patients showed the same statistically significant association of amount of vascular amyloid and dose of APOE4 allele (Table 1). Amyloidotic vessels in APOE4 homozygotes often included leptomeningeal vessels and large and small vessels in the cerebral wall. Parenchymal vessels were often surrounded by a plaquelike accumulation of amyloid [plaquelike angiopathy of Scholz (19)].

Average Neuritic Plaque Counts Are Increased in APOE4/4 Homozygotes. We examined 69 autopsy reports for possible association of APOE genotype with neuritic plaque count. In four of five cortical regions, the average number of neuritic plaques in silver-stained material was greater in APOE4 than in APOE3 homozygotes (Table 1). Neuritic plaque counts did not correlate with duration of illness. Average counts were increased and related to APOE4 allele dosage in frontal, temporal, and parietal cortex and were borderline significant in the CA1 subfield of hippocampus.

Table 1. Neuropathological and immunochemical characteristics of brains of patients with sporadic AD

	APOE3/3	APOE3/4	APOE4/4
	n = 47	n = 64	n = 23
Average age at death, yr	76.4	79.1	75.8
Average illness duration, yr	7.7	8.5	9.0
Data from autopsy reports and ro	utine pathologic	al stains	
Congophilic amyloid angiopathy,			
average grade ( $0 = none$ , $1 = trace$ , $2 = present$ )			
40 cases by report	n = 15	n = 11	n = 14
	0.27	0.80	1.92*
53 cases by review	n = 20	n = 16	n = 17
	0.40	1.16	1.76*
Neuritic plaques,			
average number per low-power field (2.92 mm <sup>2</sup> )	n = 25	n = 28	n = 16
Middle frontal gyrus	55	82	87†
Superior temporal gyrus	59	77	86 <sup>‡</sup>
Inferior parietal lobule	61	68	86 <sup>§</sup>
Entorhinal cortex	27	34	27
Hippocampus (CA1)	10	13	15
Neurofibrillary tangles,			
average number per high-power field (0.72 mm <sup>2</sup> )	n = 30	n = 44	n = 21
Middle frontal gyrus	6	7	8
Superior temporal gyrus	7	9	13
Inferior parietal lobule	7	10	8
Entorhinal cortex	31	35	42
Hippocampus (CA1)	26	37	48
Data from immunocytoc	hemical studies		
A <sub>B</sub> -immunoreactive vessels,			
average grade ( $0 = none$ , $1 = trace$ , $2 = present$ )	n = 8	n = 5	n = 6
Middle frontal gyrus/hippocampus	0.50	0.80	2.00¶
$A\beta$ -immunoreactive plaques,			
% area occupied			
Middle frontal gyrus	n = 7	n = 4	<i>n</i> = 6
Strongly immunoreactive	4.5	9.7	31.4*
Weakly immunoreactive	12.5	4.2	5.8
Total plaques	16.9	13.9	37.2¶
Hippocampus	n = 6	n = 3	n = 6
Strongly immunoreactive	5.6	14.3	32.8
Weakly immunoreactive	7.5	2.6	5.3
Total plaques	13.2	16.9	38.2¶
Neuritic plaques,			
% area occupied			
Middle frontal gyrus	n = 4		n = 4
	6.5		20.2¶

Significant differences between the three allele groups are indicated by the following symbols: \*, P  $< 0.00001; \dagger, P < 0.0002; \ddagger, P < 0.01; \$, P < 0.02; \P, P < 0.001; \parallel, P < 0.0001.$ 

Average Neurofibrillary Tangle Counts Are Mildly Increased in APOE4 Homozygotes. For 95 patients, the autopsy reports mentioned neurofibrillary tangle counts. In all five of the cortical regions presented above, the average number of neurofibrillary tangles was greater in APOE4 compared with APOE3 homozygotes (Table 1). However, the average neurofibrillary tangle count for these cortical regions is positively correlated (P < 0.01) with apparent duration of illness. The slight increase in average neurofibrillary tangle counts in APOE4 homozygotes apparently represents the upward trend in duration of illness associated with APOE4 (Table 1).

Immunocytochemical Analysis of Amyloid Deposition in Sporadic AD Patients. The large increase in amyloid deposition noted in APOE4 compared with APOE3 homozygotes with sporadic AD includes both vascular amyloid deposition (Fig. 1, Table 1) and deposition in senile plaques (Fig. 1 A and B). To confirm these differences qualitatively and quantitatively, we compared immunoreacted material from six patients homozygous for APOE4, seven patients homozygous for APOE3, and four patients who were heterozygous (APOE3/4). Low-power views of cerebral cortex reveal the typical increased overall  $A\beta$  immunoreactivity observed in paired sections of frontal cortex from five APOE4 homozygotes (Fig. 2 Right) and five APOE3 homozygotes (Fig. 2 Left). Plaques in APOE4/4 cases were more numerous and somewhat larger, often including a vessel, and were darker than those observed in APOE3/3 sections processed in parallel under identical conditions.

Quantitative Analysis of  $A\beta$ -Immunoreactive Plaques. Three microscopic fields from immunoreacted sections of frontal cortex and hippocampus from the above patients were chosen to represent the maximal density of  $A\beta$ -immunoreactive plaques observed in that section and quantitated (see lower part of Table 1). There was a highly significant, 5- to 7-fold greater average area covered by strongly  $A\beta$ immunoreactive plaques (P < 0.00001) in APOE4 compared with APOE3 homozygotes in both cortical areas. APOE3/4 patients are intermediate.

In several APOE3/3 patients, very weakly immunoreactive plaques were present and their number tended to be higher than in APOE4/4 cases. These lighter plaques can be seen in the background of several of the APOE3 homozygote cases in Fig. 2 (Fig. 2A, E, and G). Nevertheless, the average total area covered by all A $\beta$ -immunoreactive plaques, both weakly and strongly immunoreactive, was 2- to 3-fold greater (P < 0.001) in APOE4 homozygotes compared with APOE3 homozygotes in both cortical areas (Table 1).

**Comparison with Neuritic Plaques.** Additional semiadjacent sections of frontal cortex from eight of the above patients were immunostained with an antibody to neurofilament protein (SMI-34) to test whether plaque density identified by neuritic content also varied between the *APOE3* and *APOE4* homozygotes as suggested by autopsy report counts. Although the number and total area covered by neuritic plaques (as defined by SMI-34 immunoreactivity) is less than that for amyloid plaques (as defined by A $\beta$  immunoreactivity) (see bottom of Table 1), comparison of area covered by plaques in semiadjacent sections shows a significant and linear correlation for the two methods of plaque detection in these eight patients (P < 0.006, r = 0.73). The area covered by neuritic plaques is significantly greater in *APOE4* than in *APOE3* homozygotes (P < 0.001).

## DISCUSSION

Extracellular A $\beta$  deposits are considered characteristic neuropathological features of AD (1-6, 22, 35). Several studies have noted that the amount of A $\beta$  deposits in cerebral vessels and the density of senile or neuritic plaques can vary widely from case to case (2, 22). The results of the present study

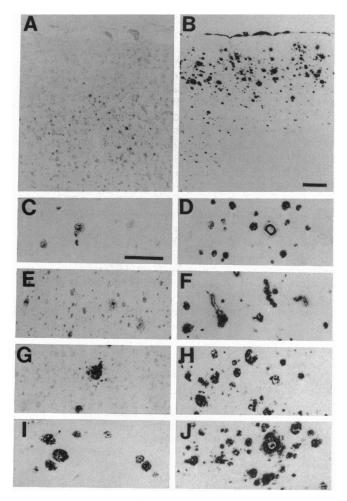

FIG. 2.  $A\beta$  immunoreactivity in formic acid-treated paraffin sections of middle frontal gyrus stained from five AD patients with *APOE3/3* genotype (*A*, *C*, *E*, *G*, *I*) and five AD patients with *APOE4/4* genotype (*B*, *D*, *F*, *H*, *J*). Pairs are matched for duration of illness. *APOE3/3* brain sections have few darkly stained plaques, although some patients show numerous weakly stained diffuse plaques (*A* and *E*). In contrast,  $A\beta$  immunoreactivity in *APOE4/4* patients is more intense and extensive than in *APOE3/3* patients, with numerous darkly stained plaques, vessels, and subpial deposits (*B*, *D*, *F*, *H*, *J*). (*A* and *B* were photographed at 25×; *C*-*J*, at 100×. Bar indicates 500 µm in *B* and 200 µm in *C*.)

demonstrate that the amount of histologically identified A $\beta$  in vessels and plaques in the cerebral cortex of patients with sporadic late-onset AD is a direct function of their APOE genotype. We found increased amyloid deposits in vessels by using both Congo red staining and specific immunocytochemistry for  $A\beta$ , and increased density of strongly  $A\beta$ immunoreactive plaques in patients homozygous for APOE4 compared with patients homozygous for APOE3. APOE3/4 patients were intermediate. There is a statistically significant association between the degree of  $A\beta$  deposition in both vessels and plaques and the dosage of APOE4 (Table 1). Thus, APOE genotype in sporadic late-onset AD explains much of the variability in extent of amyloid deposition previously noted in AD patients, particularly for vascular amyloid (19-22). Differences in brain weight, gender ratio, apparent duration of illness, and age at death were not factors. The present study addresses only  $A\beta$  immunoreactivity in two regions (hippocampus and middle frontal gyrus) of cerebral cortex of patients dying with AD. The high amount of A $\beta$  observed in some APOE4/4 and -3/4 patients with short duration of illness suggests that increased  $A\beta$ 

deposition may be present in some persons with APOEA allele who are not demented.

The observed association of increased  $A\beta$  deposits with APOE4 may reflect a direct pathogenetic role for apoE isoforms in amyloid deposition (23, 24, 27, 30, 31). Recent in vitro biochemical studies have demonstrated isoformspecific interactions of apoE with  $A\beta$  that might account for greater aggregation of A $\beta$  with apoE4 isoform in vivo (30, 31). apoE immunolocalization in our cases confirms previous studies of AD that suggest that apoE is present in cells, cerebral vessels, and plaques, where it could interact with either APP or fragments of APP such as  $A\beta$  (23, 28, 29). In normal human brain and nervous tissue, apoE is localized in astrocytes and microglial cells (36). In brains of patients with AD as well as other amyloidoses, apoE immunoreactivity is also observed in vascular endothelial cells, neurons, and neuritic processes and associated with neurofibrillary tangles (23, 28, 29).

Routine neuropathological diagnosis of AD relies on silver impregnation techniques and not on direct detection of amyloid to visualize plaques containing neuritic processes and neurons with neurofibrillary tangles (1, 2, 35). It is important to note, therefore, that the relationship between APOE genotype and  $A\beta$  deposition was also reflected in routine neuritic plaque counts taken from the neuropathology reports of our cases (Table 1). In a subset of patients, immunocytochemical identification of neuritic plaques supported the findings in the diagnostic autopsy series. Thus, observed variation in an independently measured index of extracellular pathological feature of AD (plaques identified by neurite content) may also be closely associated with APOE genotype.

In contrast to the strong association of APOE genotype with extent of extracellular amyloid and plaque pathology of cerebral cortex (A $\beta$  deposition in vessels and plaques and neuritic plaque density), the number of neurofibrillary tangles at the time of death may be less dependent on APOE genotype. There were no statistically significant differences in the numbers of neurofibrillary tangles in several cortical regions among APOE3/3, -3/4, and -4/4 genotypes. The literature suggests that neurofibrillary tangles are endpoints of neuronal injury in a variety of neurodegenerative illnesses (37-39). The counts in the various cortical regions examined correlated strongly with duration of illness (P < 0.01) in the patients in this study.

APOE allele  $\varepsilon 4$  (APOE4) is a proposed susceptibility gene or biological risk factor in late-onset familial and sporadic AD (23, 24). The association of APOE4 with a distinct neuropathological phenotype is consistent with the proposed role of apoE4 as an autosomal codominant genetic trait in lateonset AD (24, 25). APP,  $A\beta$ , and other proteins must all be considered as possible substrates for the effect of apoE genotype on susceptibility to AD. Other genetic and environmental factors may also be discovered for late-onset AD.

This work was conducted with the support of National Institute on Aging Leadership and Excellence in Alzheimer's Disease Award AG-07922, National Institute on Aging Alzheimer's Disease Center Award AG-05128 to A.D.R., National Institute of General Medical Sciences Clinical Research Center Grant RR-30, and numerous contributions, less than \$100, to the Joseph and Kathleen Bryan Alzheimer's Disease Research Center.

- 1. Khachaturian, Z. S. (1985) Arch. Neurol. 52, 1097-1105.
- Mirra, S. S., Heyman, A., McKeel, S., Sumi, S. M., Crain, B. J., Brownlee, L. M., Vogel, F. S., Hughes, J. P., van Belle, G. & Berg, L. 2. (1991) Neurology 41, 479–486.
- Selkoe, D. J., Bell, D. S., Podlisny, M. B., Price, D. L. & Cork, L. C. 3. (1987) Science 235, 873-877.
- Allsop, D., Landau, M., Kidd, M., Lowe, J. S., Reynolds, G. P. & 4. Gardner, A. (1986) Neurosci. Lett. 68, 252-256.

- 5. Ikeda, S., Allsop, D. & Glenner, G. G. (1989) Prog. Clin. Biol. Res. 317, 313-323.
- Hyman, B. T., Tanzi, R. E., Marzloff, K., Barbour, R. & Schenk, D. 6.
- (1992) J. Neuropathol. Exp. Neurol. 51, 76–83. Goldgaber, D., Lerman, M. I., McBride, O. W., Saffioti, U. & Gajdusek, D. C. (1987) Science 235, 877–880. 7.
- Tanzi, R. E., Gusella, J. F., Watkins, P. C., Bruns, G. A., St. George-Hyslop, P., Van Keuren, M. L., Patterson, D., Pagan, S., Kurnit, D. M. & Neve, R. L. (1987) Science 235, 880-884.
- Kang, J., Lemaire, H. G., Unterbeck, A., Salbaum, J. M., Masters, C. L., Grzeschik, K. H., Multhaup, G., Beyreuther, K. & Muller-Hill, B.
- (1987) Nature (London) 325, 733-736. Oltersdorf, T., Fritz, L. C., Schenk, D. B., Lieberburg, I., Johnson-Wood, K. L., Beattie, E. C., Ward, P. J., Blacher, R. W., Dovery, H. F. 10. & Sinha, S. (1989) Nature (London) 341, 144-147.
- Van Nostrand, W. E., Wagner, S. L., Suzuki, M., Choi, B. H., Farrow, J. S., Geddes, J. W., Cotman, C. W. & Cunningham, D. D. (1989) Nature (London) 341, 546-549.
- Goate, A., Chartier-Harlin, M.-C., Mullan, M., Brown, J., Crawford, F., 12. Fidani, L., Giuffra, L., Haynes, A., Irving, N., James, L., Mant, R., Newton, P., Rooke, K., Roques, P., Talbot, C., Pericak-Vance, M., Roses, A., Williamson, R., Rossor, M., Owen, M. & Hardy, J. (1991) Nature (London) 349, 704-706.
- Chartier-Harlin, M.-C., Crawford, F., Houlden, H., Warren, A., Hughes, D., Fidani, L., Goate, A., Rossor, M., Roques, P., Hardy, J. & 13. Mullan, M. (1991) Nature (London) 353, 844-846.
- Murrell, J., Farlow, M., Ghetti, B. & Benson, M. D. (1991) Science 254, 97-99.
- 15. Hendriks, L., van Duijn, C. M., Cras, P., Cruts, M., van Hul, W., van Harskamp, F., Warren, A., McInnis, M. G., Antonarakis, S. F., Martin, J.-J., Hofman, A. & van Broeckhoven, C. (1992) Nat. Genet. 1, 218-221.
- Mullan, M., Crawford, F., Axelman, K., Houlden, H., Lilius, L., Winblad, B. & Lannfelt, L. (1992) Nat. Genet. 1, 345-347.
- Pericak-Vance, M. A., Yamaoka, L. H., Haynes, C. S., Speer, M. C., Haines, J. L., Gaskell, P. C., Jr., Hung, W.-Y., Clark, C. M., Heyman, A. L., Trofatter, J. A., Eisenmenger, J. P., Gilbert, J. R., Lee, J. E., 17. Alberts, M. J., Dawson, D. V., Bartlett, R. J., Earl, N. J., Siddique, T., Vance, J. M., Conneally, P. M. & Roses, A. D. (1988) Exp. Neurol. 102, 271-279
- 18. Pericak-Vance, M. A., Bebout, J. L., Gaskell, P. C., Jr., Yamaoka, L., Hung, W.-Y., Alberts, M. J., Walker, A. P., Bartlett, R. J., Hanes, C. A., Welsh, K. A., Earl, N. L., Heyman, A., Clark, C. M. & Roses, A. D. (1991) Am. J. Hum. Genet. 48, 1034-1050.
- Scholz, W. (1938) Z. Gesamte Neurol. Psychiatr. 162, 694-715.
- 20. Mandybur, T. I. (1975) Neurology 25, 120-126.
- Glenner, G. G. (1981) Ann. Pathol. 1, 105-108. 21.
- Joachim, C. L., Morris, J. H. & Selkoe, D. J. (1988) Ann. Neurol. 24, 22. 50-56.
- 23. Strittmatter, W. J., Saunders, A. M., Schmechel, D., Pericak-Vance, M., Enghild, J., Salvesen, G. & Roses, A. D. (1993) Proc. Natl. Acad. Sci. USA 90, 1977–1981.
- Saunders, A. M., Strittmatter, W. J., Schmechel, D., St. George-Hys-24. lop, P. H., Pericak-Vance, M. A., Joo, S. H., Rosi, B. L., Gusella, J. F., Crapper-McLachlan, D. R., Alberts, M. J., Hulette, C., Crain, B., Goldgaber, D. & Roses, A. D. (1993) Neurology 43, 1467-1472.
- Corder, E., Saunders, A. M., Strittmatter, W. J., Schmechel, D. E., Gaskell, P. C., Small, G. W., Roses, A. D., Haines, J. L. & Pericak-25. Vance, M. A. (1993) Science 261, 921-923.
- Gelman, B. B., Goodrum, J. & Bouldin, T. W. (1991) J. Neuropathol. 26. Exp. Neurol. 50, 383-407.
- Wisniewski, T. & Frangione, B. (1992) Neurosci. Lett. 135, 235-238.
- Diedrich, J. F., Minnigan, H., Carp, R. I., Whitaker, J. N., Race, R., Frey, W., II, & Haase, A. T. (1991) J. Virol. 65, 4759–4768. Namba, Y., Tomonaga, M., Kawasaki, H., Otomo, E. & Ikeda, K. (1991) 28.
- 29. Brain Res. 541, 163-166.
- Strittmatter, W. J., Weisgraber, K. H., Huang, D. Y., Dong, L.-M., 30. Salvesen, G. S., Pericak-Vance, M., Schmechel, D., Saunders, A. M., Goldgaber, D. & Roses, A. D. (1993) Proc. Natl. Acad. Sci. USA 90, 8098-8102.
- 31. Wisniewski, T., Golabek, A., Matsubara, E., Ghiso, J. & Frangione, B. (1993) Biochem. Biophys. Res. Commun. 192, 359-365.
- 32. Wenham, P. R., Price, W. H. & Blundell, G. (1991) Lancet 337, 1158-1159.
  - 33. Hixson, J. E. & Vernier, D. T. (1990) J. Lipid Res. 31, 545-548.
  - Lloyd, B., Brinn, N. & Burger, P. C. (1985) J. Histotech. 8, 155-156. 34.
  - Tomlinson, B. E. & Corsellis, J. A. N. (1984) in Greenfield's Neuropa-35. thology, 4th Edition, eds. Adams, J. H., Corsellis, J. A. N. & Duclen, L. W. (Wiley, New York), pp. 951–981.
  - 36. Murakami, M., Ushio, Y., Morino, Y., Ohta, J. & Matsukado, Y. (1989) J. Clin. Invest. 82, 177–188.
  - Vallet, P. G., Gunterm, R., Hof, P. R., Golaz, J., Delacourte, A., Robakis, N. K. & Bouras, C. (1992) Acta Neuropathol. 83, 170–178. Terry, R. D., Masliah, E., Salmon, D. P., Butters, N., DeTeresa, R., Hill, R., Hansen, L. A. & Katzman, R. (1991) Ann. Neurol. 30, 572–580. 37.
  - 38.
  - 39. DeKosky, S. T. & Scheff, S. W. (1990) Ann. Neurol. 27, 457-464.